Tuberculosis Caused by *Mycobacterium orygis* in Free-Ranging Rhinoceros, Nepal, 2015

Technical Appendix

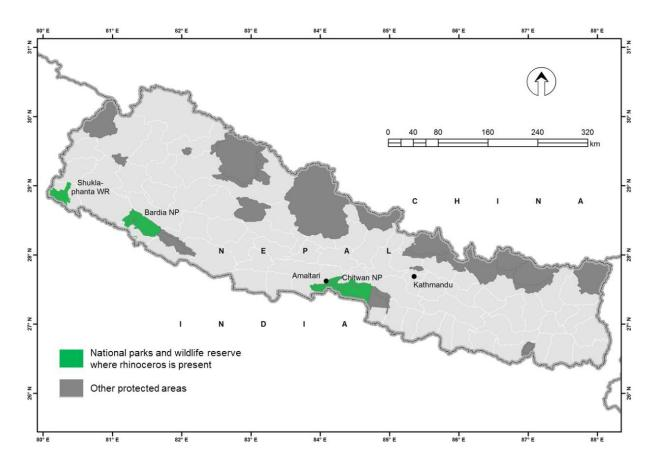

Technical Appendix Figure 1. Location of Amaltari in Chitwan National Park from where rhinoceros was found dead. Kathmandu is place of captive facility from where *Mycobacterium orygis* was reported from wild animals.

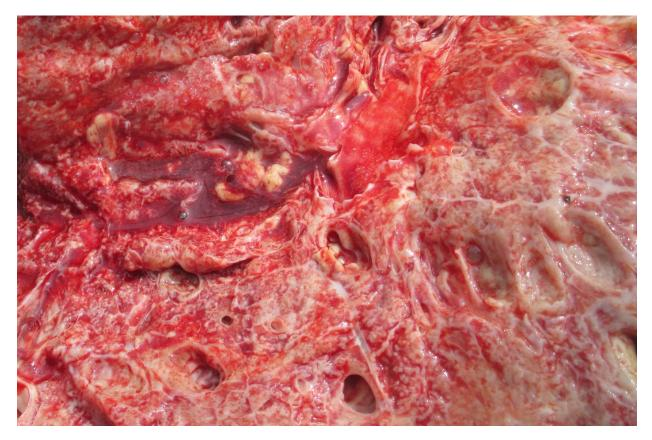

Technical Appendix Figure 2. Granulomatous tuberculosis lesion with caseous mass in lungs.